Last CRC!!!

Dr. Abeer Al-Hadidi



Case 1



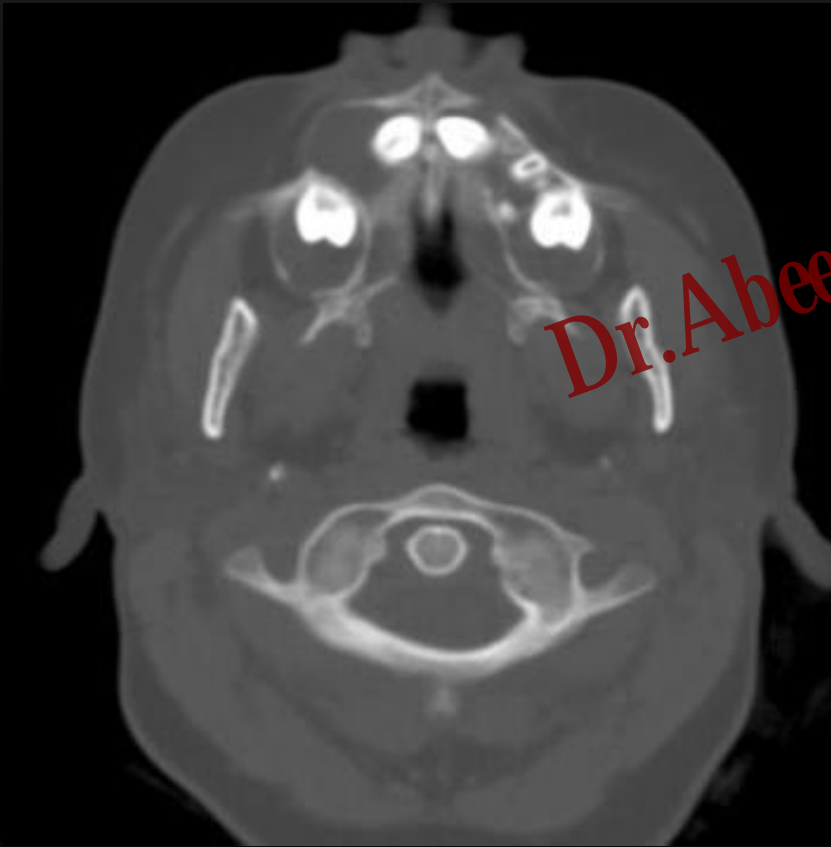

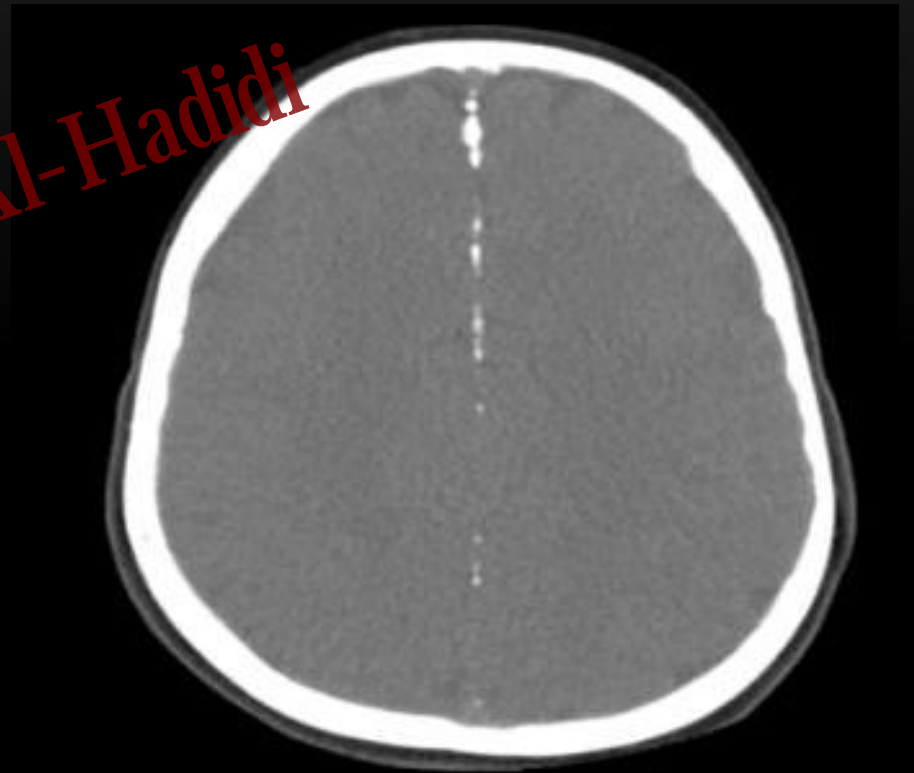

Dr. Abeer Al-Hadidi



Case 1



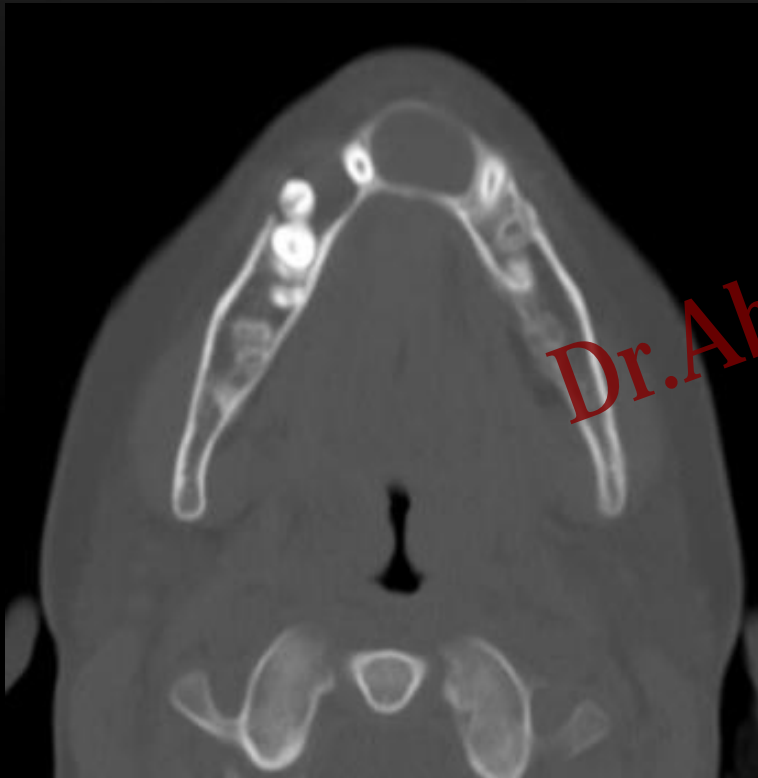

Dr. Abeer Al-Hadidi



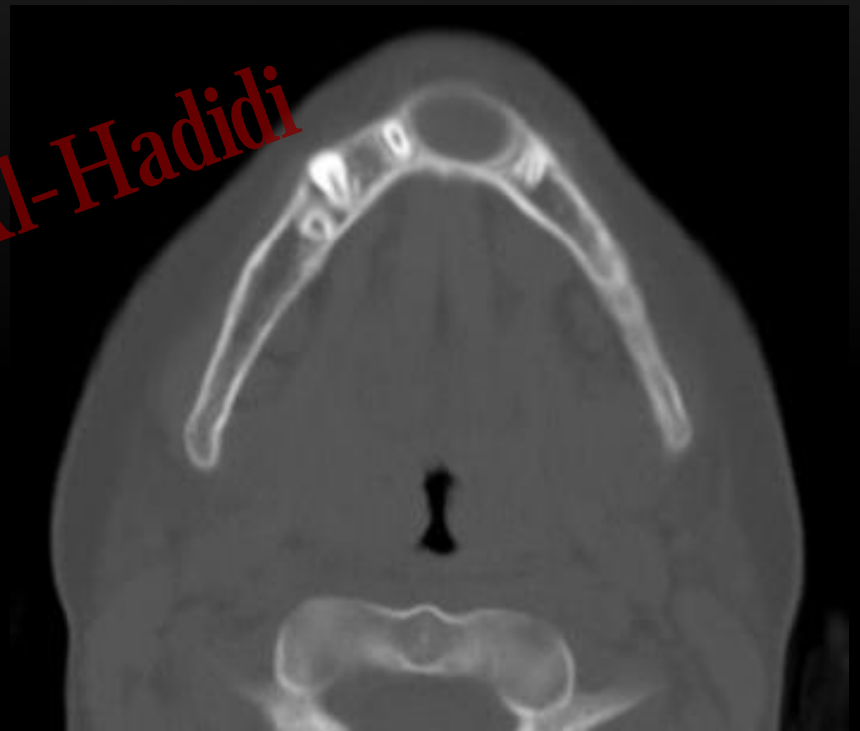

Case2



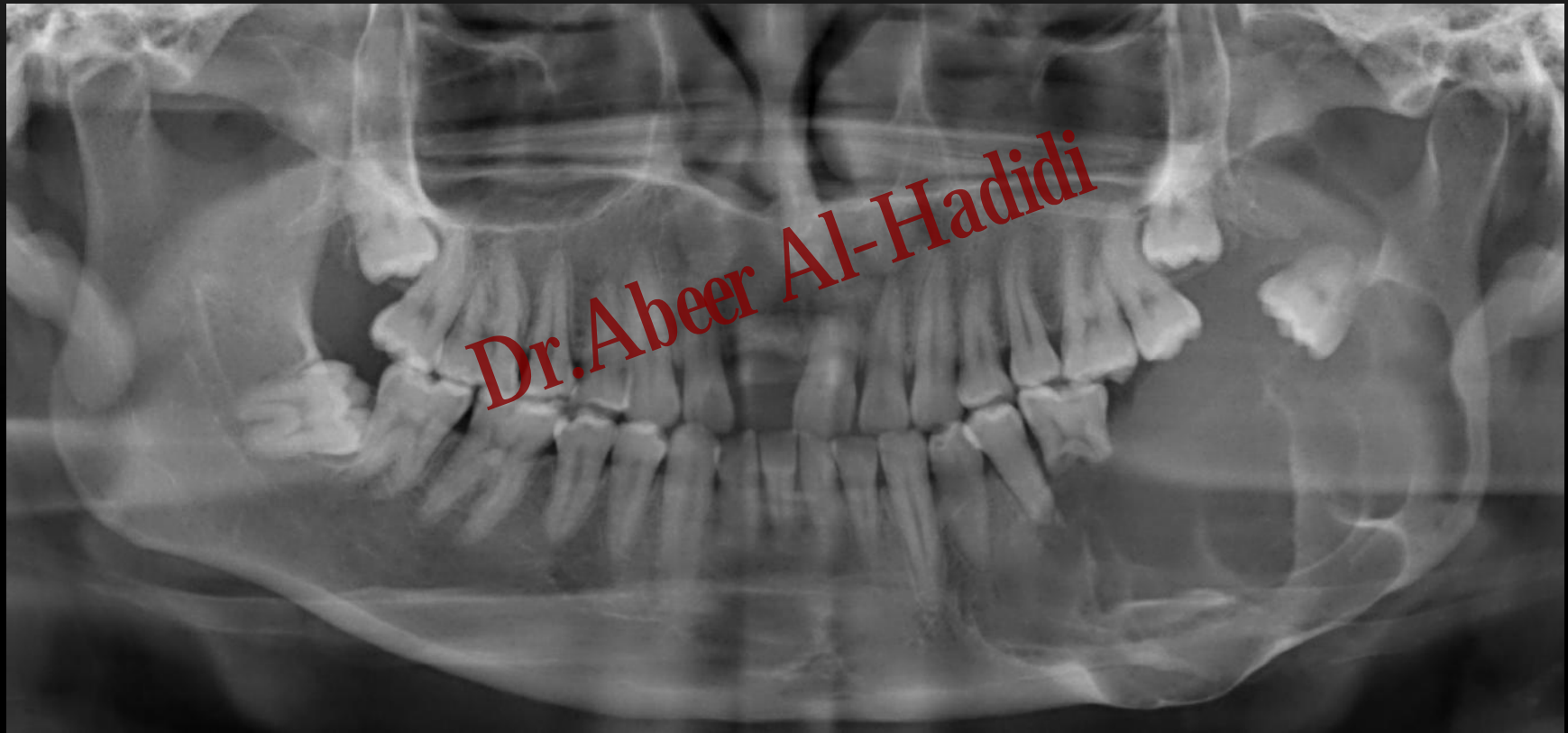

Case 3:

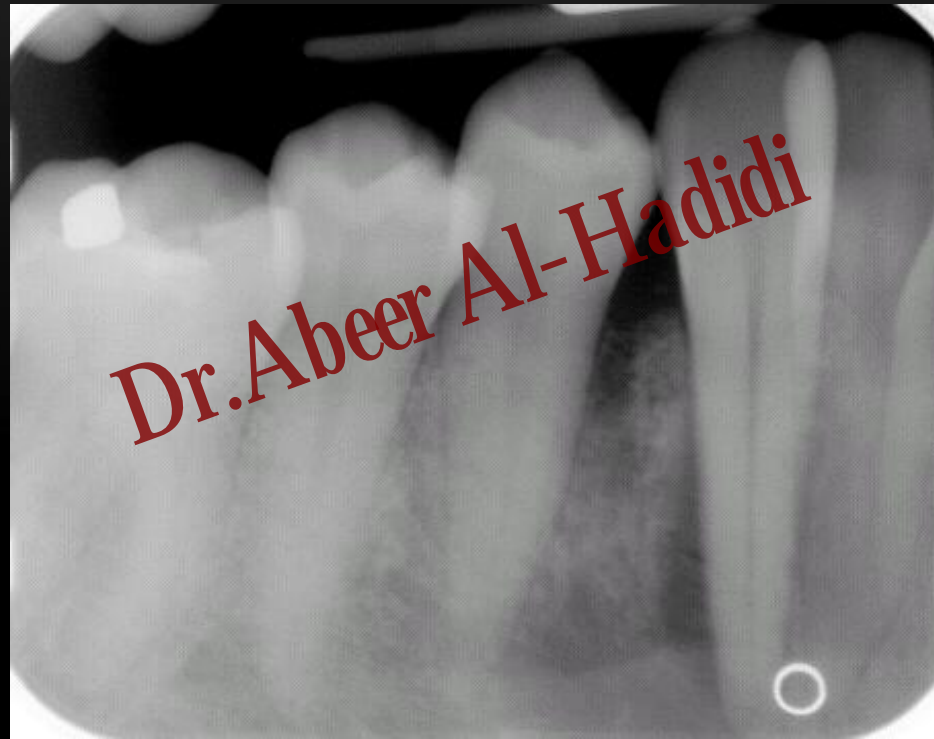

Case4:

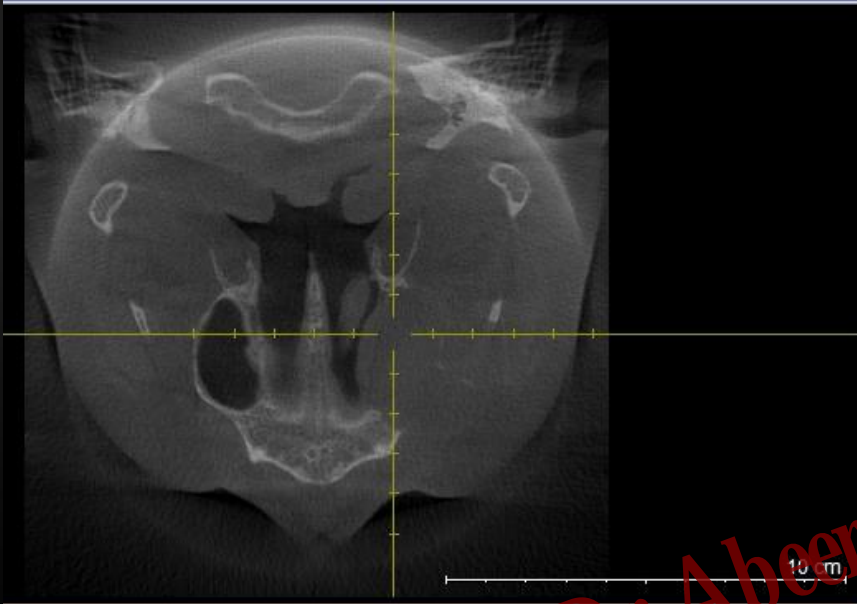

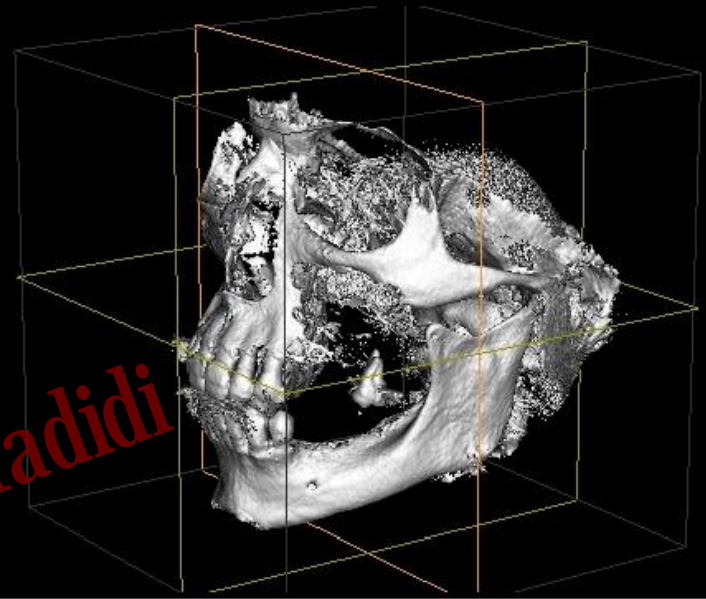

Dr. Abeer Al-Hadidi

Oblique - Sagittal

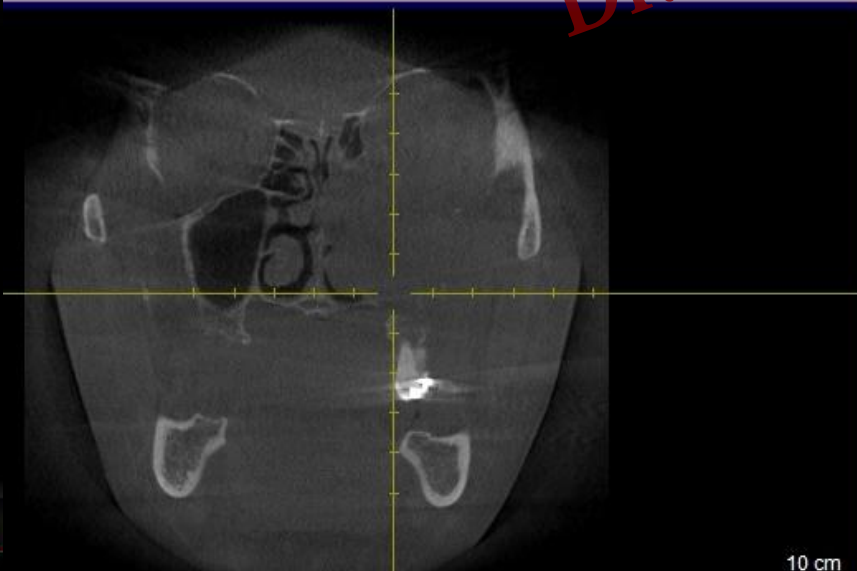

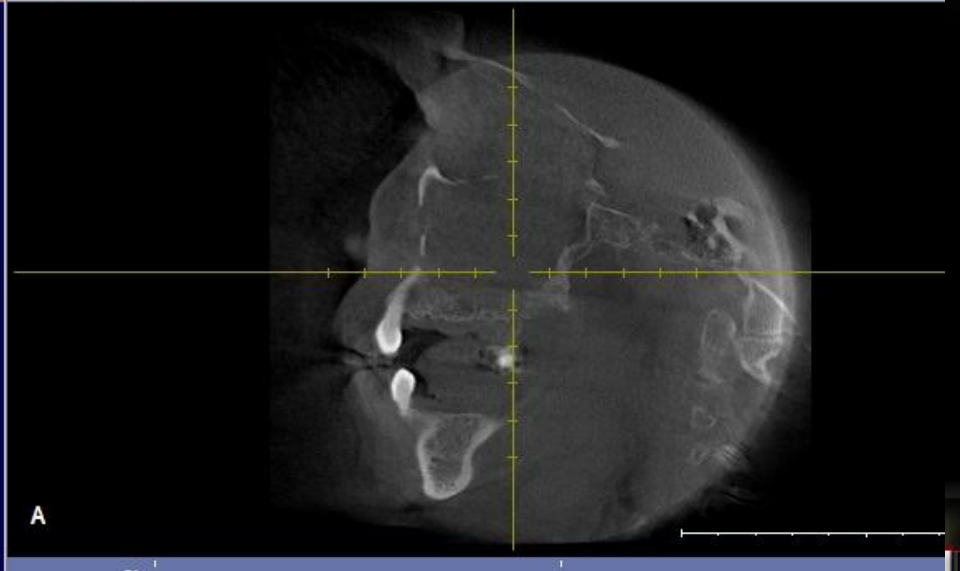

Case5:





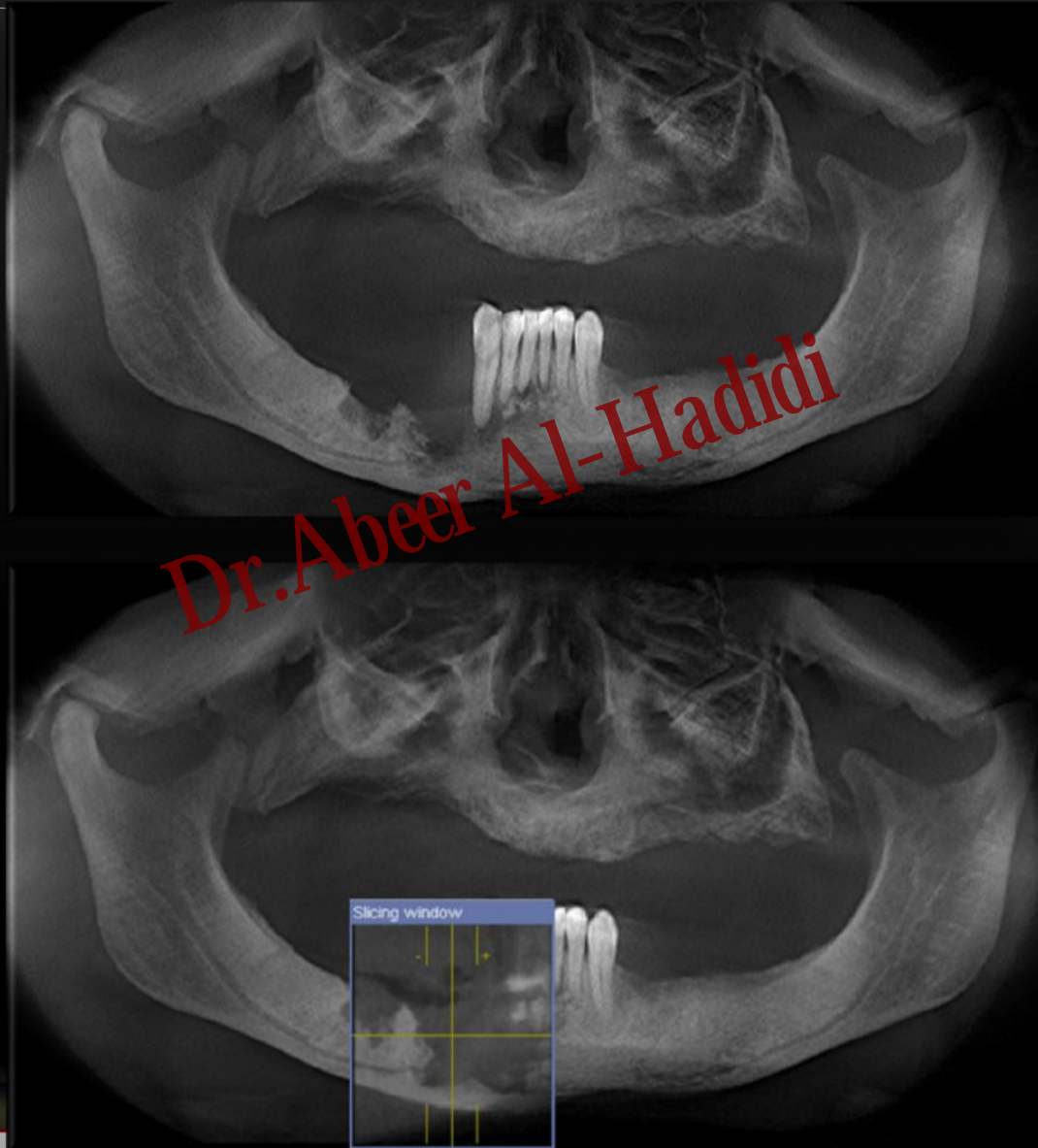

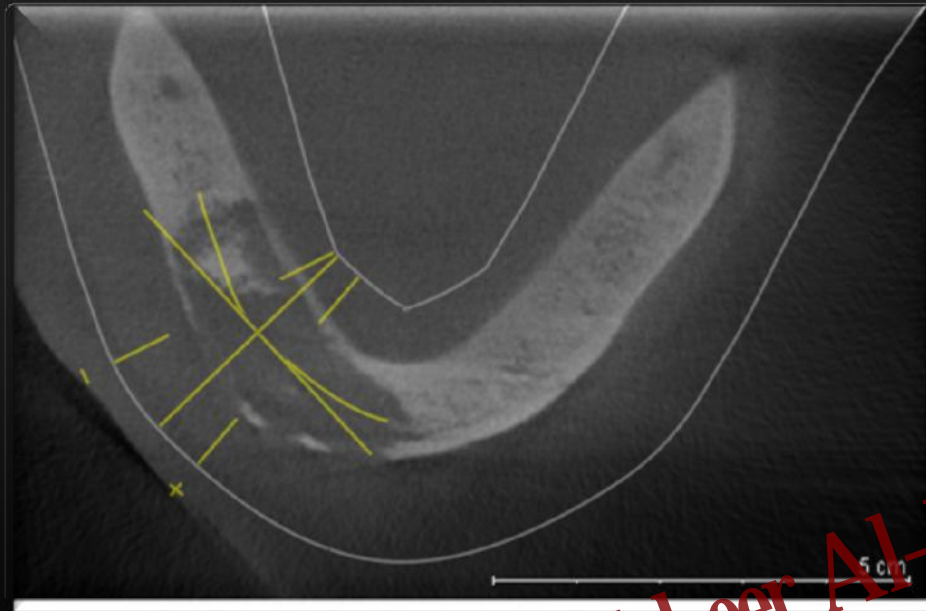

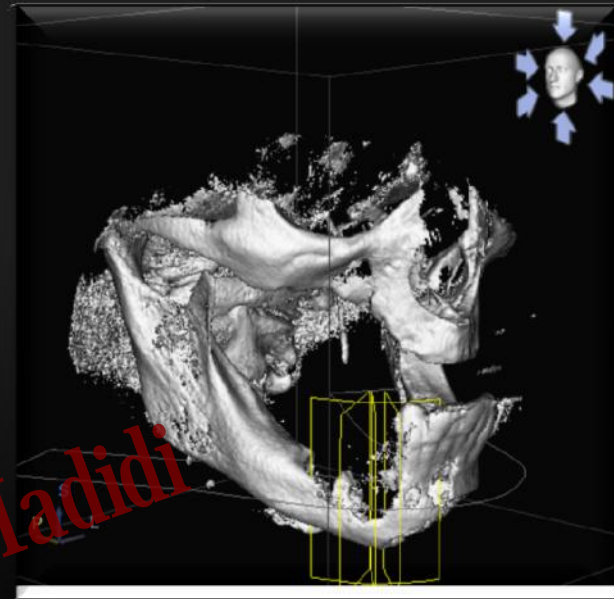

Dr. Abeer Al-Hadidi



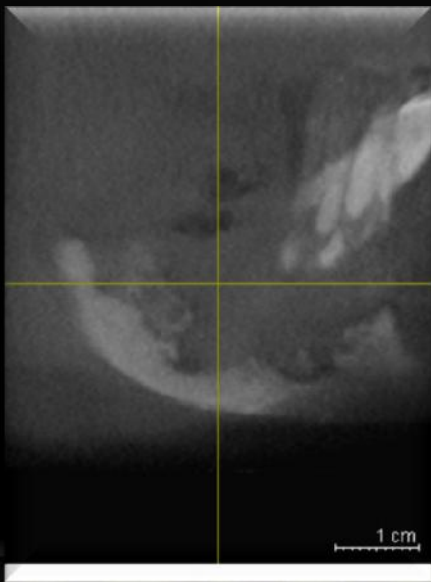

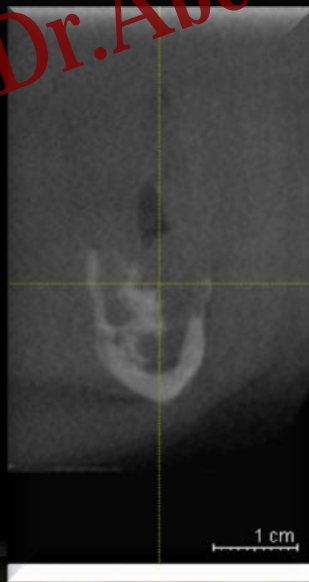

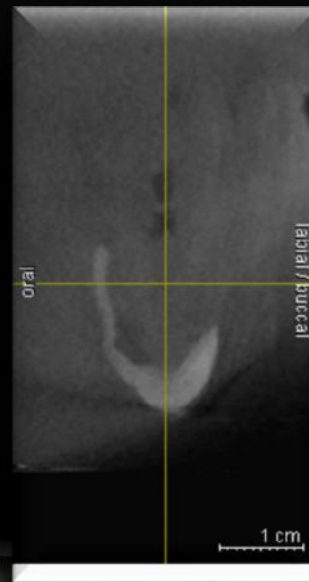

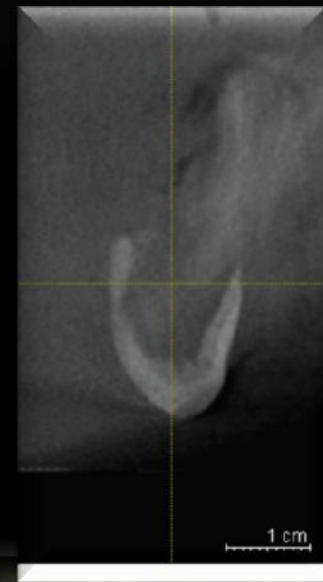

Thanks @

Dr. Abeer Al-Hadi

